CELL MORPHO

1 play · 9 players

A private kahoot



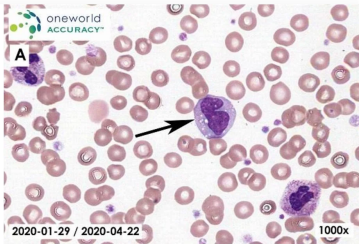

Questions (12)

1 - Quiz

รูปนี้คืออะไร?



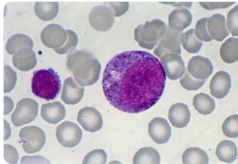

Myelobalst



Promyelocyte



myelocyte

Metamyelocyte



2 - Quiz

รูปนี้คืออะไร?



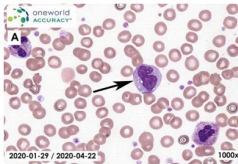

Lymphocytes



Monocyte



Neutrophils

Basophils



3 - Quiz

รูปนี้คืออะไร?



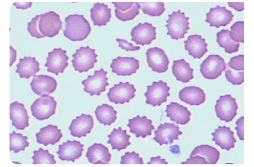

Drepanocyte



Acanthocyte



Schistocytes

Echinocyte



4 - Quiz

รูปนี้คืออะไร?



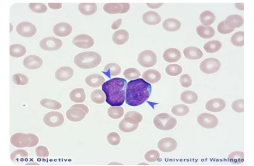

Nucleated RBC



Reactive lymphocyte



Blast

Plasma cell



5 - Quiz

รูปนี้คืออะไร?



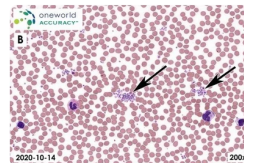

Platelet satellitism



Giant platelet



Rouleaux formation

Platelet clumping



6 - Quiz

รูปนี้คืออะไร?



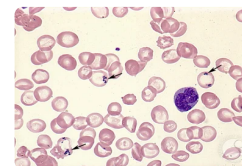

Howell-Jolly body



Pappenheimer bodies



Basophilic stippling

Dohle bodies



7 - Quiz

รูปนี้คืออะไร?



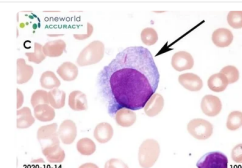

Myeloblast



Myeloblast with Auer rod



Promyelocyte



Abnormal promyelocyte with auer rods



8 - Quiz

รูปนี้คืออะไร?



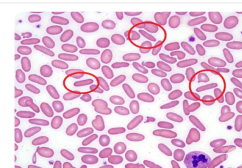

Ovalocyte



Drepanocyte



Elliptocytes

Echinocyte



9 - Quiz

รูปนี้คืออะไร?



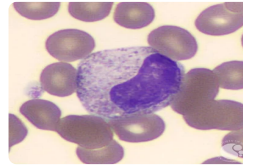

Myelobalst



Myelocyte



Metamyelocyte

Promyelocyte



10 - Quiz

รูปนี้คืออะไร?



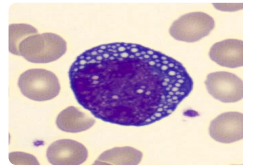

Smudge cell



Mott cell



Megakaryocyte nucleus

Plasma cell



11 - Quiz

รูปนี้คืออะไร?



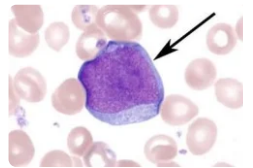

Myelobalst



Myelocyte



Promyelocyte



Meta myelocyte



12 - Quiz

รูปนี้คืออะไร?



Schistocytes



Acanthocyte



Echinocytes



Drepanocyte



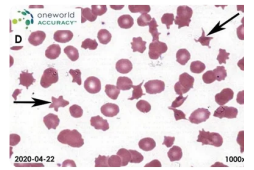

Resource credits ^